This article was downloaded by: [Canadian Research Knowledge Network] On: 15 October 2008 Access details: Access Details: [subscription number 770885181] Publisher Informa Healthcare Informa Ltd Registered in England and Wales Registered Number: 1072954 Registered office: Mortimer House, 37-41 Mortimer Street, London W1T 3JH, UK

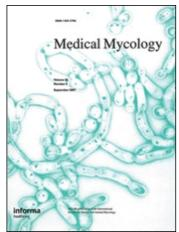

Medical Mycology

Publication details, including instructions for authors and subscription information: http://www.informaworld.com/smpp/title~content=t713694156

Mycotic pneumonia caused by Fusarium moniliforme in an alligator

P. F. Frelier^a; Lynne Sigler^b; P. E. Nelson^c ^a Alberta Department of Agriculture, Animal Health Division, Airdrie, Canada^b Devonian Botanic Garden, The University of Alberta Microfungus Collection and Herbarium, Edmonton, Canada^c Fusarium Research Centre, Department of Plant Pathology, The Pennsylvania State University, University Park, Pennsylvania, U.S.A.

Online Publication Date: 01 January 1985

To cite this Article Frelier, P. F., Sigler, Lynne and Nelson, P. E.(1985)'Mycotic pneumonia caused by Fusarium moniliforme in an alligator', Medical Mycology, 23:6, 399 — 402

To link to this Article: DOI: 10.1080/00362178585380581 URL: http://dx.doi.org/10.1080/00362178585380581

PLEASE SCROLL DOWN FOR ARTICLE

Full terms and conditions of use: http://www.informaworld.com/terms-and-conditions-of-access.pdf

This article may be used for research, teaching and private study purposes. Any substantial or systematic reproduction, re-distribution, re-selling, loan or sub-licensing, systematic supply or distribution in any form to anyone is expressly forbidden.

The publisher does not give any warranty express or implied or make any representation that the contents will be complete or accurate or up to date. The accuracy of any instructions, formulae and drug doses should be independently verified with primary sources. The publisher shall not be liable for any loss, actions, claims, proceedings, demand or costs or damages whatsoever or howsoever caused arising directly or indirectly in connection with or arising out of the use of this material.

Mycotic pneumonia caused by *Fusarium moniliforme* in an alligator

P. F. FRELIER,¹ LYNNE SIGLER² AND P. E. NELSON³

¹Animal Health Division, Alberta Department of Agriculture, Airdrie, Alberta, Canada TOM 0B0, ²The University of Alberta Microfungus Collection and Herbarium, Devonian Botanic Garden, Edmonton, Alberta, Canada T6G 2H7, and ³Fusarium Research Centre, Department of Plant Pathology, The Pennsylvania State University, University Park, Pennsylvania 16802, U.S.A.

(Accepted 20 August 1985)

Fatal pulmonary infection in a captive alligator (Alligator mississippiensis) is reported. At necropsy, the animal appeared to be in excellent nutritional condition, but a severe necrotizing bronchitis with bronchiectasis was present. Histological examination revealed numerous branched, septate, hyaline hyphae within the necrotic debris lining the bronchi and rarely infiltrating into the adjacent stroma. The fungus cultured from the lung was identified as *F. moniliforme*.

There are several reports of mycotic infections in the Order Crocodilia. The integument and lungs are the two organ systems most commonly involved [8]. Trichophyton, Aspergillus, Mucor, Rhizopus, Trichosporon, and Fusarium spp. have been isolated from cutaneous lesions [8, 9]; Candida albicans, Acremonium (= Caphalosporium) and Mucor spp. have been isolated from pulmonary lesions [8]. Previous reports of mycotic pneumonia in captive American alligators (Alligator mississippiensis) cited A. fumigatus and A. ustus [8], and Beauveria bassiana as etiologic agents [5, 6]. This report documents the first case of fatal pulmonary infection caused by F. moniliforme in a captive alligator.

A 114-kg male alligator was submitted to the Regional Veterinary Laboratory, Airdrie, for necropsy. The animal had been housed at the zoo, Calgary, Alberta, for 3 years. The ambient temperature of the exhibit measured between 18 and 24°C with a humidity less than 50%. The exhibit had a concrete floor with a small associated pond. Suspended above the floor were branches from local trees and Spanish moss imported from North Carolina. The animal was housed with two other alligators, one male and one female. They were fed weekly a mixture of herring, rats, and guinea pigs. No clinical signs were present before death.

Correspondence address: L. Sigler, The University of Alberta Microfungus Collection and Herbarium, Devonian Botanic Garden, Edmonton, Alberta, Canada T6G 2H7.

At necropsy, the animal appeared to be in excellent nutritional condition and had large amounts of abdominal and subcutaneous fat. The heart, thyroid gland, liver, testis, skeletal muscle, and subcutaneous fat showed no abnormalities. Significant findings were limited to the lungs, the surface of which was irregular. On the cut surface, there were multiple 2–4 mm pale white necrotic foci scattered throughout the parenchyma. There was bronchiectasis and emphysematous bullae formation. Many dilated bronchi were lined with white plaques of fungal hyphae (Fig. 1). The upper respiratory tract including the trachea and major bronchi showed no lesions.

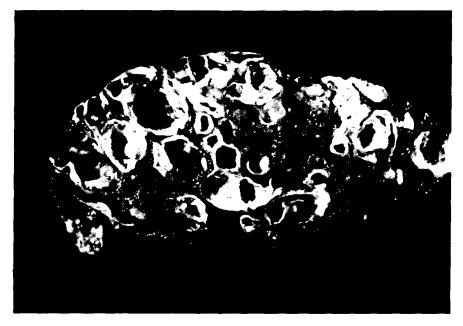

FIG. 1. Lung lobe from alligator with mycotic pneumonia. Note dilated bronchi and bullae lined with white masses of fungal hyphae.

Histologically, many bronchi and alveolar septa were lined with a dense thick layer of degenerating mononuclear acidophilic cells. Underlying this layer was a zone of infiltrating macrophages, lymphocytes and giant cells. There was necrosis of the adjacent epithelium with edema and inflammatory cell infiltration of the underlying stroma. Segmental vascular necrosis and thrombosis were present. A rare granulomatous focus consisting of acidophilic debris surrounded by macrophages, lymphocytes, and giant cells was present in an alveolar septum or in the stroma adjacent to the bronchus. Sections of lung stained by periodic acid-Schiff and Gomori's methenamine silver methods demonstrated a linear zone of hyaline, septate, occasionally branched hyphae embedded in the outer periphery of the dense layer of acidophilic cells lining bronchi (Fig. 2a). Fungal elements did not penetrate the bronchiolar basement membrane. An unusual finding was the presence of numerous conidia produced singly or in short chains within the lumen of the bronchioles (Fig. 2b).

A Fusarium-like fungus was isolated from the lung. On subculture at the University of Alberta Microfungus Collection on Phytone yeast extract agar (BBL) and on Pablum cereal agar [13] incubated at 25°C, the fungus (UAMH 4950) measured 90 mm in 14 days and was dense, cottony to felted. Colonies derived from single germinating conidia were initially creamy white, darkening to lavender, with a dark violet surface growth, reverse violet. Conidiophores were lateral, simple to sparingly

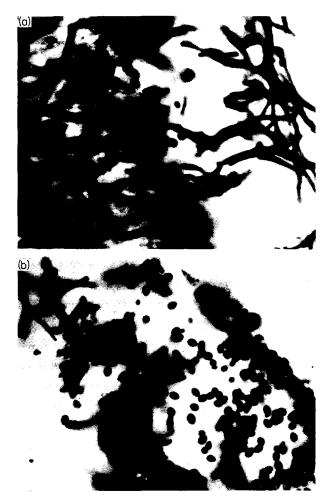

FIG. 2. Fusarium moniliforme in lung. (a) Numerous branched hyphae in the outer lining of the bronchi.
(b) Numerous conidia produced singly or in short chains in the lumen of the bronchioles. GMS, × 1000.

branched, bearing subulate monophialides, $20-30 \ \mu m \log_2 2-3 \ \mu m$ wide at the base, tapering to $1-1.5 \ \mu m$ diameter at the tip. Microconidia were produced abundantly, adhering in heads or occurring in short chains, and were hyaline, single-celled, clavate, $2-3 \times 4.5-10 \ \mu m$.

Because microconidial chains were rare, the fungus was thought to be either F. oxysporum or F. moniliforme. The presence or absence of microconidial chains is an important characteristic differentiating species of Fusarium Section Liseola [12]. Confirmation of the isolate as F. moniliforme was made at the Fusarium Research Centre, Pennsylvania, by growing the fungus on 1.5% water agar containing KCl (8 gl⁻¹) to induce formation of microconidial chains [4]. When grown on carnation leaf agar [12], the fungus produced macroconidia and monophialides typical of F. moniliforme.

Species of *Fusarium* are among the most common fungi encountered in soil and on dead and living plant material; *F. moniliforme* occurs widely in tropical and subtropical regions as a pathogen of a range of hosts including rice, sugar cane, banana, cotton, maize, etc. [3]. There are numerous reports on the toxicity of *F. moniliforme*,

and on mycotoxicoses in farm animals following exposure to contaminated feeds [2, 7, 10, 11, 14].

Despite the widespread occurrence of F. moniliforme, invasive infections in man and animals are relatively rare [1, 15, 16]. Austwick [1] correlated Fusarium infections in vertebrates with the stress of confinement, and suggested that the high incidence of cutaneous infections, particularly in aquatic reptiles, may be due to contaminated water. In the two reports of pulmonary infection caused by *B. bassiana* in captive alligators, stress brought about by sudden changes in the ambient temperature of the pens was considered to play a role in the infections [5, 6].

In the present case, the animal appeared healthy before death and may have become infected from exposure to contaminated material. Stress may also have been a contributing factor, since the death of the alligator coincided with an artificial cold period and a period of semi-hibernation. Food consumption and activity were depressed.

REFERENCES

- AUSTWICK, P. K. C. 1984. Fusarium infections in man and animals. In: M. O. Moss & J. E. Smith (eds) The Applied Mycology of Fusarium, pp. 129-140. Cambridge University Press, Cambridge.
- 2. BEASLEY, V. R., BUCK, W. B., VESONDER, R. F. & ELLIS, J. J. 1982. Feed refusal in cattle associated with *Fusarium moniliforme* in corn. *Veterinary Record*, 111, 393-394.
- 3. BOOTH, C. 1971. The Genus Fusarium, p. 237. Commonwealth Mycological Institute, Kew, Surrey.
- 4. FISHER, N. L., MARASAS, W. F. O. & TOUSSOUN, T. A. 1983. Taxonomic importance of microconidial chains in *Fusarium* section *Liseola* and effects of water potential on their formation. *Mycologia*, 75, 693–698.
- 5. FROMTLING, R. A., JENSEN, J. M., ROBINSON, B. E. & BULMER, G. S. 1979. Fatal mycotic pulmonary disease of captive American alligators. *Veterinary Pathology*, 16, 428-431.
- 6. FROMTLING, R. A., KOSANKE, S. D., JENSEN, J. M. & BULMER, G. S. 1979. Fatal Beauveria bassiana infection in a captive American alligator. Journal of the American Veterinary Medical Association, 175, 934–936.
- 7. HALIBURTON, J. C., VESONDER, R. F., LOCK, T. F. & BUCK, W. B. 1979. Equine leucoencephalomalacia (ELEM): a study of *Fusasium moniliforme* as an etiologic agent. *Veterinary and Human Toxicology*, 21, 348-351.
- JACOBSON, E. R. 1980. Mycotic diseases of reptiles. In: Montali, R. J. & Migaki, G. (eds) Proceedings of the Symposia of the National Zoological Park, Smithsonian Institution, 1978, pp. 283-290. Smithsonian Institution Press, Washington, D.C.
- 9. KUTTIN, E. S., MULLER, J., MAY, W., ALBRECHT, F. & SIGALIS, M. 1978. Mykosen bei Krokodilen. Mykosen, 21, 39-48.
- MARASAS, W. F. O., KRIEK, N. P. J., WIGGINS, V. M., STEYN, P. S., TOWERS, D. K. & HASTIE, T. J. 1979. Incidence, geographic distribution, and toxigenicity of *Fusarium* species in South African corn. *Phytopathology*, 69, 1181-1185.
- MIROCHA, C. J. 1984. Mycotoxicoses associated with Fusarium. In: M. O. Moss & J. E. Smith (eds) The Applied Mycology of Fusarium, pp. 141–155. Cambridge University Press, Cambridge.
- 12. NELSON, P. E., TOUSSOUN, T. A. & MARASAS, W. F. O. 1983. Fusarium Species: An Illustrated Manual for Identification, p. 193. Pennsylvania State University Press.
- PADHYE, A. E., SEKHON, A. S. & CARMICHAEL, J. W. 1973. Ascocarp production by Nannizzia and Arthroderma on keratinous and non-keratinous media. Sabouraudia, 11, 109-114.
- RABIE, C. J., MARASAS, W. F. O., THIEL, P. G., LUBBEN, A. & VLEGGAAR, R. 1982. Moniliformin production and toxicity of different *Fusarium* species from Southern Africa. *Applied and Environmental Microbiology*, 43, 517-721.
- REBELL, G. 1981. Fusarium infections in human and veterinary medicine. In: P. E. Nelson, T. A. Toussoun & R. J. Cook (eds) Fusarium: Diseases, Biology, Taxonomy, pp. 210-220. Pennsylvania State University Press.
- 16. RIPPON, J. W. 1982. Medical Mycology, 2nd edn, p. 842, W. B. Saunders, Philadelphia.
- 17. WHEELER, M. S., MCGINNIS, M. R., SCHELL, W. A. & WALKER, D. H. 1981. Fusarium infection in burned patients. American Journal of Clinical Pathology, 75, 304-311.
- YOUNG, N. A., KWON-CHUNG, K. J., KUBOTA, T. T., JENNINGS, A. E. & FISHER, R. I. 1978. Disseminated infection by *Fusarium moniliforme* during treatment for malignant lymphoma. *Journal of Clinical Microbiology*, 7, 589-594.